

PennHIP Report

Referring Veterinarian: Dr Dwight Sinner	Clinic Name: Siskiyou Veterinary Hospital
Email: info@siskiyovet.com	Clinic Address: 100 W. Stewart Ave. Medford, OR 97501
	Phone: (541) 773-1335
	Fax: (541) 772-3654

Patient Information

Client: LOGAN, DANA	Tattoo Num:
Patient Name: GINGER	Patient ID: 25790GINGER
Reg. Name:	Registration Num:
PennHIP Num: 149361	Microchip Num: 992001000107207
Species: Canine	Breed: GOLDEN RETRIEVER
Date of Birth: 17 Mar 2019	Age: 20 months
Sex: Female	Weight: 62 lbs/28.1 kgs
Date of Study: 16 Nov 2020	Date Submitted: 16 Nov 2020
Date of Report: 18 Nov 2020	

Findings

Distraction Index (DI): Right DI = 0.41, Left DI = 0.40.
Osteoarthritis (OA): **No radiographic evidence of OA for either hip.**
Cavitation/Other Findings: No cavitation present.

Interpretation

Distraction Index (DI): The laxity ranking is based on the hip with the greater laxity (larger DI). In this case the DI used is 0.41.

OA Risk Category: The DI is between 0.31 and 0.49. This patient is at mild risk for hip OA.

Distraction Index Chart:

GOLDEN RETRIEVER



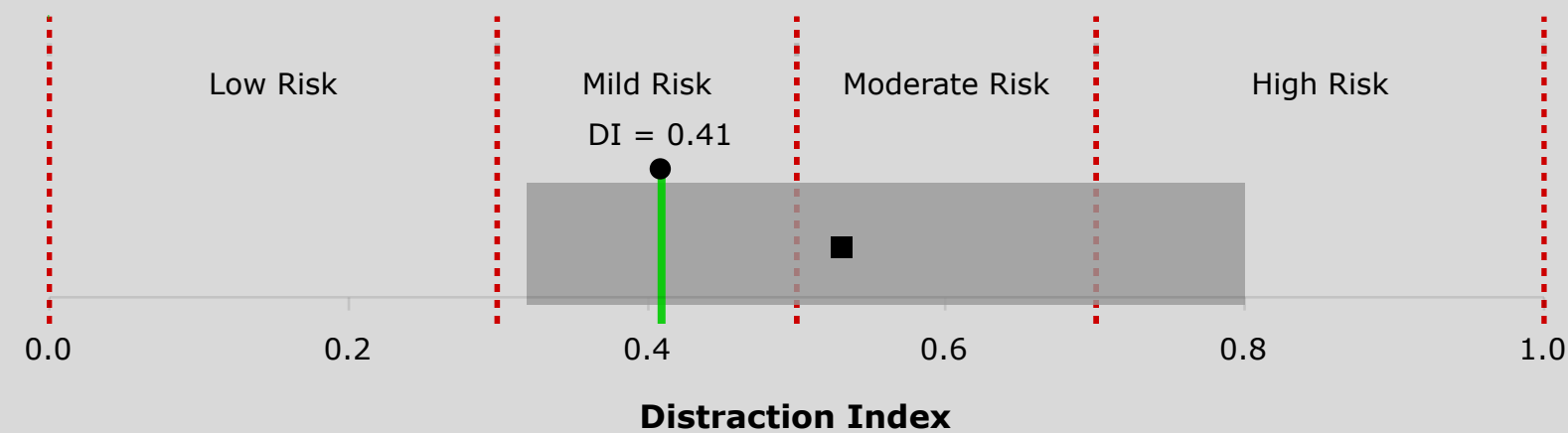

BREED STATISTICS: This interpretation is based on a cross-section of 21663 canine patients of the GOLDEN RETRIEVER breed in the AIS PennHIP database. The gray strip represents the central 90% range of DIs (0.32 - 0.80) for the breed. The breed average DI is 0.53 (solid square). The patient DI is the solid circle (0.41).

SUMMARY: The degree of laxity (DI = 0.41) falls within the central 90% range of DIs for the breed. This amount of hip laxity places the hip at a mild risk to develop hip OA. **No radiographic evidence of OA for either hip.**